

# EXHIBIT HH

# Influence of implantation interval on the long-term biocompatibility of surgical mesh

B. Klosterhalfen\*†‡, K. Junge§, B. Hermanns\*† and U. Klinge†‡§

\*Institute of Pathology, †German Centre of Excellence for Biomaterial and Implant Pathology, §Department of Surgery and ‡Interdisciplinary Centre of Clinical Science BIOMAT, Rhenish Westfalian Technical High School-Aachen, Aachen, Germany

Correspondence to: Dr B. Klosterhalfen, Institute of Pathology, Technical University of Aachen, Pauwelsstrasse 30, 52074 Aachen, Germany (e-mail: klosterhalfen@pat.rwth-aachen.de)

**Background:** The aim was to study the long term tissue response to polypropylene mesh.

**Methods:** This was a retrieval study that investigated 76 polypropylene meshes with a median implantation interval of 18 (range 2–180) months. Mesh was explanted following hernia recurrence, infection or pain. The median implantation interval was 20 (range 4–180) months in the recurrence group, 30 (range 5–48) months in the pain group and 10 (range 2–56) months in the infection group ( $P < 0.05$ , infection *versus* pain or recurrence). The inflammatory response was determined by immunohistochemistry of macrophages (CD68), polymorphonuclear granulocytes (CD15) and T and B lymphocytes (CD3 and CD20). The cell turnover within the interface mesh fibre recipient tissue was measured by TUNEL for apoptosis or DNA strand breaks, Ki67 for cell proliferation and heat shock protein (HSP) 70 for cell stress.

**Results:** With the exception of HSP 70, levels of all variables decreased over time. Sex, age, type of previous operation or location of the mesh did not have a significant influence.

**Conclusion:** Long term incorporated polypropylene mesh in humans has a more favourable tissue response with increasing implantation interval.

Paper accepted 24 March 2002

British Journal of Surgery 2002, **89**, 1043–1048

## Introduction

In the 1960s the introduction of surgical mesh was a revolutionary and unorthodox step in hernia repair. Modern hernia surgery is no longer imaginable without the application of these biomaterials, leading to about one million implantations each year worldwide. The net like alloplastic mesh is used to close the hernia defect and, with extended overlap, to reinforce the abdominal wall.

Surgical mesh is regarded as inert and biocompatible. However, knowledge about the long term biocompatibility and tissue response of mesh in humans is still poor, although a few reports exist<sup>1,2</sup>. Nearly all the available data on the biological behaviour of these implants are from animal experiments<sup>3–15</sup>.

The aim of the present study was to evaluate the biocompatibility of surgical mesh that was explanted as a result of a clinical complication such as infection, hernia recurrence or chronic pain. All mesh specimens were collected between 1995 and 2001 at different European

centres of hernia surgery and sent to the Centre of Biomaterial and Implant Pathology, Aachen. The aim was to study the local tissue reaction at the interface between surgical mesh and recipient tissue, and to identify changes that occurred since implantation, similar to a previous study<sup>16</sup>.

## Materials and methods

### Tissue samples

Seventy six full explants of a standard polypropylene mesh (Marlex®, CR Bard, Murray Hill, New Jersey, USA) were collected after revision operations at various hospitals in Europe. All mesh specimens were originally implanted for abdominal wall hernia repair. The mesh had been implanted in the groin ( $n = 49$ , 64 per cent) or in the anterior abdominal wall ( $n = 27$ , 36 per cent), either in the inguinal subfascial area using the Lichtenstein method ( $n = 29$ , 38 per cent), in the preperitoneal submuscular

space by open or laparoscopic procedures ( $n = 32$ , 42 per cent) or in front of the fascia in an onlay position ( $n = 15$ , 20 per cent). Immediately after explantation all mesh samples were fixed in 10 per cent buffered formalin at the donating centre and sent by mail to the Institute of Pathology in Aachen, together with relevant clinical data.

### Morphological study

All mesh specimens were studied by light microscopy. Tissue samples were sliced into  $0.3 \times 1.0$  cm pieces from representative lateral parts and from the centre of the mesh, and embedded in paraffin. Additionally, visibly striking areas, such as folds or node formations, were investigated. Between ten and 15 sections  $4 \mu\text{m}$  thick were stained with haematoxylin and eosin, as well as with periodic acid Schiff plus diastase and Elastic van Gieson.

### Immunohistochemistry

Light microscopy was complemented by immunohistochemistry, which was performed on paraffin embedded material using the avidin biotin complex method with diaminobenzidine as chromogen. The procedure was repeated twice for each sample at different timepoints.

### Antibodies

Antibodies used in this study included polyclonal rabbit antihuman CD3 (DAKO, Hamburg, Germany) 1 : 50 as pan marker for T lymphocytes, polyclonal rabbit antihuman CD20 (DAKO) 1 : 50 as pan marker for B lymphocytes, monoclonal mouse antihuman CD68 (DAKO) 1 : 50 as a pan marker for macrophages, monoclonal antihuman CD15 (Becton Dickinson, Heidelberg, Germany) 1 : 10 as a marker for polymorphonuclear granulocytes (PMNs), polyclonal rabbit anti heat shock protein (HSP) 70 (DAKO) 1 : 200 and monoclonal anti HSP 70/heat shock core protein 70 (BIOMOL, Hamburg, Germany) 1 : 200 as markers for the cell stress response, and monoclonal human Ki67 (= MIB1) (DIANOVA, Hamburg, Germany) 1 : 10 as a marker of cell proliferation.

### TUNEL

TUNEL histochemistry was performed by means of an *in situ* apoptosis detection kit (Apoptag®; Oncor, Hamburg, Germany). All steps were done according to the supplier's instructions. Briefly, paraffin embedded sections  $4 \mu\text{m}$  thick were taken from each mesh specimen, fixed to slides

by heating at  $60^\circ\text{C}$ , deparaffinized and rehydrated. After digestion with 0.02 per cent trypsin in phosphate buffered saline (PBS) at room temperature and washing in PBS, the sections were incubated in buffer A (potassium cacodylate 200 mmol/l, Tris 0.025 mmol/l, bovine serum albumin 0.25 mg/ml, pH 6.6) for 5 min. The sections were then incubated with a labelling solution containing terminal digoxin labelled thymidine, biotinylated 16 2' deoxyuridine 5' triphosphate and cobalt chloride 1.5 mmol/l in buffer A at  $37^\circ\text{C}$  for 1 h. The reactions were terminated by rinsing in a buffer containing sodium chloride 300 mmol/l and sodium citrate 30 mmol/l, pH 7. The sections were washed three times in PBS for 5 min. For light microscopy, the labelled DNA fragments were visualized by incubating the sections with streptavidin conjugated alkaline phosphatase followed by reaction with medium containing fast red as chromogen. The slides were then washed, counter stained with methyl green and mounted in Permount® medium (Merck, Darmstadt, Germany).

### Morphometry

Morphometric evaluation consisted of a quantitative cell analysis of the inflammatory reaction and soft tissue reaction. Variables measured were the percentage share area of the inflammatory infiltrate (partial volume), connective tissue and vessels, as well as the percentage of macrophages, lymphocytes, PMNs and fibroblasts, including the expression of TUNEL, Ki67 and HSP 70 in these cells.

The share areas were determined in five haematoxylin and eosin stained slides at a grid of ten fields ( $0.300 \mu\text{m}$ ;  $100 \times$ , area  $0.1 \text{ mm}^2$ ) in ten random fields per slide. The number of cells was counted again with a grid of ten points in the interface mesh fibre recipient tissues ( $0.150 \mu\text{m}$ ,  $400 \times$ , area  $625 \mu\text{m}^2$ ) in ten fields per slide.

### Statistical analysis

The influence of the clinical variables on the tissue response was tested for significance by analysis of variance with least significant difference modification according to Bonferroni. The Pearson correlation coefficient was calculated as an indicator of the association between the implantation interval and morphometric data. Multivariate analysis was used to verify independent effects for indication, implantation time, implantation technique and mesh location, patient sex and age. Statistical significance was assumed at  $P < 0.05$ . All data are shown as mean(s.d.) unless otherwise stated.



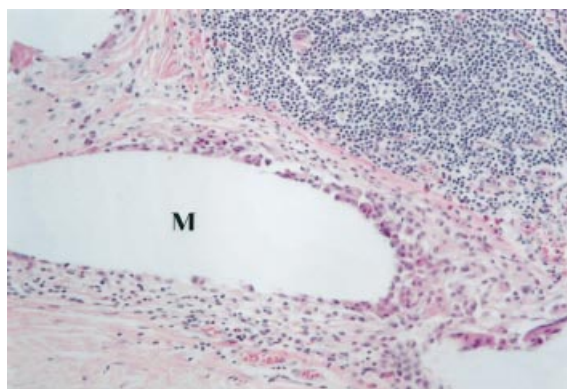

a 12 months



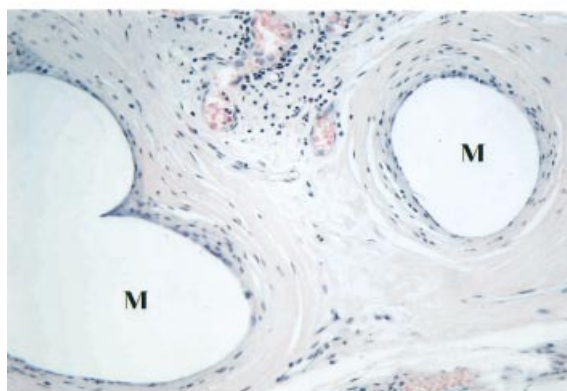

b 180 months

**Fig. 1** Typical histological aspect after **a** 12 months and **b** 180 months of implantation; note the decreased inflammatory reaction at the interface and the surrounding scar formation after 180 months (**b**). M, mesh fibre (haematoxylin and eosin stain, original magnification  $\times 200$ )

## Results

Between 1995 and 2001 a total of 76 explanted specimens of polypropylene mesh (Marlex<sup>®</sup>) were collected. The mesh came from 52 men and 24 women with a mean age of 55(11) and 52(15) years respectively. Eight patients were below the age of 40 years. The main indications for explantation were infection ( $n = 19$ , 25 per cent), chronic pain ( $n = 10$ , 13 per cent) or hernia recurrence ( $n = 47$ , 62 per cent). The median duration of incorporation was 20 (range 4–180) months in patients who had mesh removal for recurrence, 30 (range 5–48) months for pain, and 10 (range 2–56) months for infection ( $P < 0.05$ , infection *versus* pain or recurrence). There were no significant differences between the three groups with regard to implantation procedure or patient sex. Patients with an onlay mesh were significantly older (61(13) years) than those with a preperitoneal mesh (51(12) years) ( $P < 0.05$ ) or an inguinal, subfascial mesh (54(13) years). Some 28 per cent of all reoperations for recurrent hernia were performed within 1 year of mesh implantation, 58 per cent within the first 2 years and 24 per cent after 3 years. The rate of infection was similarly distributed between both sexes and all locations.

## General macroscopic and microscopic observations (Fig. 1 and Table 1)

All removed polypropylene mesh had an intense scar formation with considerable shrinkage and folding. In most cases, fixation sutures were still in place. All mesh demonstrated a chronic persisting foreign body reaction with formation of a fibrous capsule, even years after implantation. Overt infection increased the local inflammatory response and in most cases decreased the induction of connective tissue.

**Table 1** Tissue response around polypropylene mesh removed for hernia recurrence, pain or infection

	Recurrence	Pain	Infection
Duration of incorporation (months)	29.8(30.4)	28.3(17.0)	14.2(12.8)*
Partial volume of inflammatory infiltrate (%)	34.8(12.1)	34.6(12.4)	44.9(9.5)*
Partial volume of connective tissue (%)	41.2(8.6)	35.0(8.8)	30.8(11.7)†
Partial volume of vessels (%)	9.8(2.3)	9.6(2.4)	8.3(2.3)†
Macrophages	36.6(7.9)	35.5(5.8)	44.5(11.6)*
Polymorphonuclear granulocytes	7.8(3.1)	7.4(4.8)	18.0(3.6)*
Lymphocytes	7.0(3.2)	7.0(2.5)	9.0(3.8)†
Fibroblasts	16.7(6.5)	16.6(7.4)	13.0(5.3)†
TUNEL (% positive)	24.6(12.4)	24.5(9.1)	40.6(15.6)*
Ki67	21.1(9.5)	23.2(11.2)	31.5(13.9)†
HSP 70	50.6(21.7)	45.5(21.9)	23.7(14.1)*

Values are mean(s.d.). HSP, heat-shock protein. \* $P < 0.05$  *versus* recurrence or pain; † $P < 0.05$  *versus* recurrence (least significant difference Bonferroni test)

A predominant foreign body reaction with typical foreign body granulomas including epithelioid cells and giant cells was observed. Smaller numbers of PMNs were detected regularly at the interface between mesh and recipient tissues. The inflammatory process was accompanied by a pronounced perifilamentous fibrosis with extensive deposition of collagen fibres. In the interface of the mesh the collagen fibres were basically orientated parallel to the polypropylene threads. In addition, the pores were filled with collagen rich connective tissue. The polypropylene mesh was integrated in a complete three dimensional scar plate.

### Tissue and cellular response (Fig. 2)

There were no significant differences between mesh removed for pain and mesh removed for recurrence with regard to inflammatory partial volume, partial volume of vessels and connective tissue, and the number of macrophages, PMNs, lymphocytes, fibroblasts and cells positive for TUNEL, Ki67 or HSP 70.

Comparison of all data indicated a significant effect of incorporation interval ( $P < 0.01$ ), with a decrease in the partial volume of inflammatory cells ( $r = 0.651$ ). In contrast, the amount of connective tissue ( $r = 0.189$ ) and the partial volume of vessels remained constant over time ( $r = 0.047$ ). The amount of fat tissue correlated inversely with the level of scar formation ( $r = 0.556$ ).

The time course of the inflammatory infiltrate corresponded to a similar decrease in the relative cell numbers in the interface between surgical mesh and recipient tissues, in particular of macrophages ( $r = 0.478$ ) and PMNs ( $r = 0.522$ ). Simultaneously, the local cell turnover was markedly lowered (Ki67;  $r = 0.494$ ). The number of TUNEL positive cells in the interface decreased with time ( $r = 0.508$ ,  $P < 0.01$ ), although in the case of mesh infection, at a raised level ( $P < 0.01$ ). Over time the number of fibroblasts remained almost constant or even decreased ( $r = 0.161$ ;  $P = 0.16$ ). In contrast, a marked increase in HSP 70 positive cells was detected ( $r = 0.530$ ) with increasing implantation interval.

A high partial volume of inflammatory infiltrate ( $r = 0.592$ ,  $P < 0.01$ ) with increased numbers of macrophages ( $r = 0.389$ ,  $P < 0.01$ ) and PMNs ( $r = 0.701$ ,  $P < 0.01$ ) was significantly associated with an increased level of TUNEL positive and proliferating cells ( $r = 0.619$ ,  $P < 0.01$ ) and, in contrast, to a decreased expression of HSP 70 ( $r = 0.812$ ,  $P < 0.01$ ) as a marker of the cell stress response.

Finally, the presence of infection led to a significant increase in macrophages, PMNs and lymphocytes and a decrease in fibroblasts ( $P < 0.05$ ).

### Discussion

Modern surgical hernia repair depends increasingly on synthetic mesh for reconstruction of the abdominal wall. Despite the undisputed advantage of the polypropylene mesh currently available, reports of complications after implantation are increasing. Minor local complaints such as seroma, discomfort and decreased abdominal wall mobility are frequent, and observed in about one half of patients. Serious complications such as recurrence, chronic and persisting pain and infection, including fistula formation, are rare<sup>17–20</sup>, but sometimes force a surgeon to remove the surgical mesh. Mesh specimens obtained as a result of reoperation offer a unique insight into the long term behaviour of these implants and therefore an overview of their biocompatibility.

It is surprising that data about the long term biocompatibility of surgical mesh, which has now been in clinical use for more than 40 years, are not available. Mesh now represents numerically the largest group of alloplastic implants most frequently used in modern medicine. Since 1995 the authors have systematically collected and analysed explanted surgical mesh specimens. By 2001 approximately 350 samples of various mesh modifications had been gathered from hernia centres from all over Europe. In the present study a group of 76 Marlex<sup>®</sup> mesh specimens was selected to investigate the local reaction of tissues in contact with the mesh. The main questions to be answered were whether the tissue response changed over time and whether morphological data could be correlated with the reason for mesh removal. It should be stressed that the findings cannot simply be extrapolated to mesh in uncomplicated hernias; failure of mesh repair due to technical problems during the operation cannot be excluded in this study.

Analysis of the local tissue response indicated a uniform reaction of all patients to the polypropylene mesh. While the quantity and severity of the typical inflammatory reaction varied considerably between patients, the nature of the reaction was identical. Moreover, the tissue response in humans was almost identical to the morphological observations in various animals models<sup>3,5,12,13,15,21</sup>. These data clearly document an increase in the biocompatibility of polypropylene mesh during long term implantation. Over time, there was a decreased inflammatory reaction and an increase in HSP 70 expression running inversely to the level of inflammation<sup>22</sup>. Even 15 years after implantation, the longest observation in this study, a persisting chronic foreign body reaction could still be detected, implying that mesh is never completely inert with respect to local inflammatory processes.

In conjunction with the increasing biocompatibility during implantation, most of the serious complications

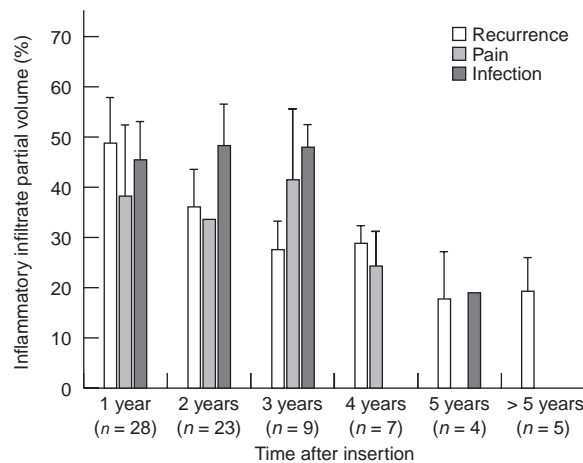

**a** Inflammatory cells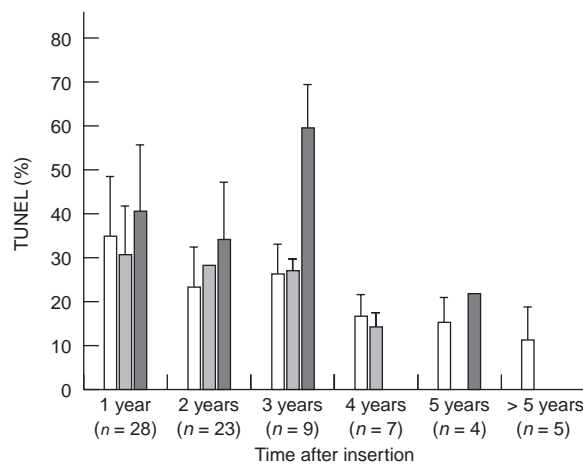 **c** TUNEL-positive cells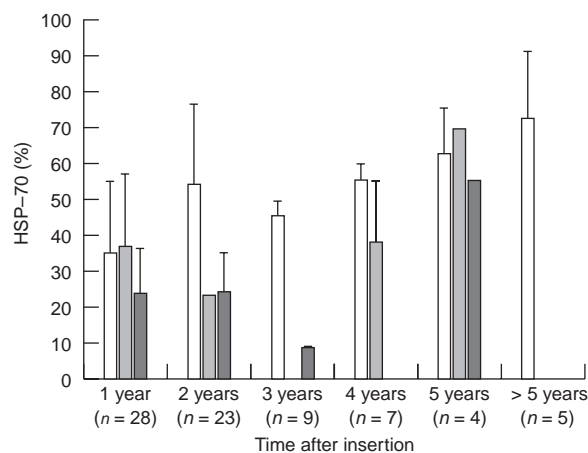 **e** Heat-shock protein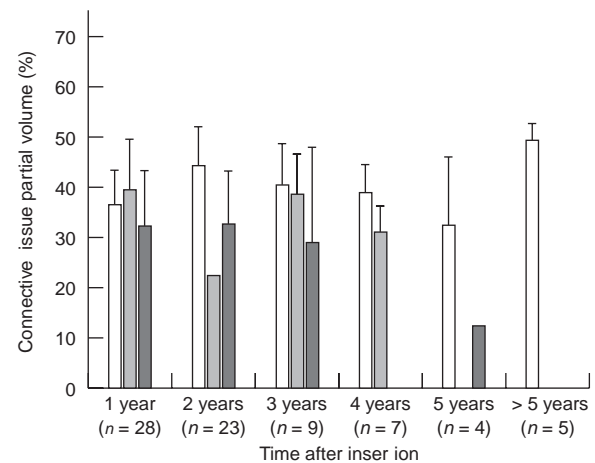 **b** Connective tissue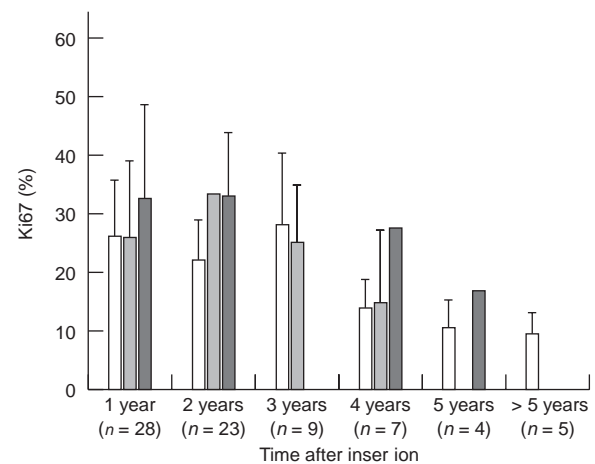 **d** Ki67

**Fig. 2** Tissue and cellular response to standard polypropylene mesh removed for recurrent hernia, pain or infection according to time after insertion. Values are mean(s.d.). **a** Partial volume of all inflammatory cells, **b** partial volume of connective tissue formation, **c** percentage of TUNEL positive cells, **d** percentage of Ki67 positive cells and **e** percentage of heat shock protein (HSP) 70 positive cells



that required reoperation, namely recurrence, chronic pain or infection, occurred within 3 years of implantation. Whether the increased foreign body reaction and inflammatory response in the first 3 years of mesh incorporation is causally related to the observed rate of serious complications, or whether it just reflects the selection of mesh failures for study, remains open to conjecture. Complications 5 years after implantation were extremely rare in all mesh samples recorded in Aachen. However, the delay before explantation of mesh for infection of up to 56 months, for chronic pain of up to 48 months and for recurrence of up to 180 months indicated that in many clinical studies the morbidity rates are underestimated.

Not surprisingly, the tissue response was most affected by concomitant infection, leading to a significantly enhanced inflammatory reaction. However, it was striking that there was little difference in inflammatory response in mesh removed for recurrence or chronic pain, contradicting the possibility of a specific tissue reaction as an underlying cause for either complication.

### Acknowledgements

This work was supported by a BMBF grant project no. 01KS9503/9 for the Interdisciplinary Centre of Clinical Science BIOMAT/Rhenish Westfalian Technical High School Aachen and by the Deutsche Forschungsgemeinschaft Kl 1320/2 1.

### References

- 1 Usher FC, Ochsner J, Tuttle LJ Jr. Use of Marlex mesh in the repair of incisional hernias. *Am Surg* 1958; **24**: 969 74.
- 2 Usher F. Hernia repair with Marlex mesh. *Arch Surg* 1962; **84**: 325 8.
- 3 Bellon JM, Contreras LA, Bujan J, Palomares D, Carrera San Martin A. Tissue response to polypropylene meshes used in the repair of abdominal wall defects. *Biomaterials* 1998; **19**: 669 75.
- 4 Matapurkar BG, Bhargava A, Dawson L, Sonal B. Regeneration of abdominal wall aponeurosis: new dimension in Marlex peritoneal sandwich repair of incisional hernia. *World J Surg* 1999; **23**: 446 50.
- 5 Greenawalt KE, Butler TJ, Rowe EA, Finneral AC, Garlick DS, Burns JW. Evaluation of sepramesh biosurgical composite in a rabbit hernia repair model. *J Surg Res* 2000; **94**: 92 8.
- 6 Arnaud JP, Eloy R, Adloff M, Grenier JF. Prosthetic materials and wound healing. Critical evaluation of six different materials. *Int Surg* 1978; **63**: 7 9.
- 7 Bellon JM, Contreras LA, Bujan J, Carrea San Martin A. Experimental assay of a Dual Mesh polytetrafluoroethylene prosthesis (non porous on one side) in the repair of abdominal wall defects. *Biomaterials* 1996; **17**: 2367 72.
- 8 Bellon JM, Bujan J, Contreras LA, Carrera San Martin A, Jurado F. Comparison of a new type of polytetrafluoroethylene patch (Mycro Mesh) and polypropylene prosthesis (Marlex) for repair of abdominal wall defects. *J Am Coll Surg* 1996; **183**: 11 18.
- 9 Elliott MP, Juler GL. Comparison of Marlex mesh and microporous teflon sheets when used for hernia repair in the experimental animal. *Am J Surg* 1979; **137**: 342 4.
- 10 Schlechter B, Marks J, Shillingstad RB, Ponsky JL. Intraabdominal mesh prosthesis in a canine model. *Surg Endosc* 1994; **8**: 127 9.
- 11 Klinge U, Klosterhalfen B, Muller M, Ottinger AP, Schumpelick V. Shrinking of polypropylene mesh *in vivo*: an experimental study in dogs. *Eur J Surg* 1998; **164**: 965 9.
- 12 Klosterhalfen B, Klinge U, Schumpelick V, Tietze L. Polymers in hernia repair common polyester vs. polypropylene surgical meshes. *J Mat Sci* 2000; **35**: 4769 76.
- 13 Klinge U, Klosterhalfen B, Muller M, Anurov M, Ottinger A, Schumpelick V. Influence of polyglactin coating on functional and morphological parameters of polypropylene mesh modifications for abdominal wall repair. *Biomaterials* 1999; **20**: 613 23.
- 14 Klosterhalfen B, Klinge U, Henze U, Bhardwaj R, Conze J, Schumpelick V. Morphological correlation of functional abdominal wall mechanics after mesh implantation. *Langenbecks Arch Chir* 1997; **382**: 87 94.
- 15 Klosterhalfen B, Klinge U, Schumpelick V. Functional and morphological evaluation of different polypropylene mesh modifications for abdominal wall repair. *Biomaterials* 1998; **19**: 2235 46.
- 16 Klosterhalfen B, Klinge U, Hermanns B, Schumpelick V. Pathology of traditional surgical nets for hernia repair after long term implantation in humans. *Chirurg* 2000; **71**: 43 51.
- 17 Leber GE, Garb JL, Alexander AI, Reed WP. Long term complications associated with prosthetic repair of incisional hernias. *Arch Surg* 1998; **133**: 378 82.
- 18 Delany HM. Intraperitoneal mesh a word of caution. *Surg Endosc* 1994; **8**: 287 8.
- 19 Morris Stiff GJ, Hughes LE. The outcomes of nonabsorbable mesh placed within the abdominal cavity: literature review and clinical experience. *J Am Coll Surg* 1998; **186**: 352 67.
- 20 Kaufman Z, Engelberg M, Zager M. Fecal fistula: a late complication of Marlex mesh repair. *Dis Colon Rectum* 1981; **24**: 543 4.
- 21 Klinge U, Klosterhalfen B, Conze J, Limberg W, Obolenski B, Ottinger AP *et al*. Modified mesh for hernia repair that is adapted to the physiology of the abdominal wall. *Eur J Surg* 1998; **164**: 951 60.
- 22 Klosterhalfen B, Klinge U, Tietze L, Henze U, Muys L, Mittermayer C *et al*. Expression of heat shock protein 70 (HSP70) at the interface of polymer implants *in vivo*. *J Mat Sci Mater Med* 2000; **11**: 175 81.